



Epiphyseal Cleft: A Misleading Radiologic Finding

This is the peer reviewed (post-print) version of the following article:

Original

Epiphyseal Cleft: A Misleading Radiologic Finding / Trevisan, M., Elefante, P., Cattaruzzi, E., Rozzo, M., Carbone, M., Barbi, E., Magnolato, A.. - In: THE JOURNAL OF PEDIATRICS. - ISSN 0022-3476. - STAMPA. - 226:(2020), pp. 305-306. [10.1016/j.jpeds.2020.07.068]

Availability:

This version is available at: 11368/3025824 since: 2022-07-17T12:56:00Z

Publisher:

Published

DOI:10.1016/j.jpeds.2020.07.068

Terms of use:

Some rights reserved. More details in the PostPrint rights section below.

License:

Attribution-NonCommercial-NoDerivatives 4.0 International

Publisher copyright

--

(Article begins on next page)

Omar Niss, MD

Department of Pediatrics

University of Cincinnati College of Medicine

Cancer and Blood Diseases Institute

Cincinnati Children's Hospital Medical Center

Cincinnati, Ohio

References

1. Weinberg SG, Lubin A, Wiener SN, Deoras MP, Ghose MK, Kopelman RC. Myelofibrosis and renal osteodystrophy. *Am J Med* 1977;63:755-64.
2. Butt YM, Chen W. Myelofibrosis secondary to renal osteodystrophy. *Blood* 2016;128:2104.
3. Sethi SK, Bansal SB, Wadhwani N, Makasana M, Nandwani A, Kher V, et al. Myelofibrosis-induced erythropoietin-resistant anemia due to severe refractory hyperparathyroidism. *Kidney Int Rep* 2018;3:1010-4.
4. Rao DS, Shih MS, Mohini R. Effect of serum parathyroid hormone and bone marrow fibrosis on the response to erythropoietin in uremia. *N Engl J Med* 1993;328:171-5.
5. Nomura S, Ogawa Y, Osawa G, Katagiri M, Harada T, Nagahana H. Myelofibrosis secondary to renal osteodystrophy. *Nephron* 1996;72: 683-7.
6. Azevedo PDGG, Cardoso PSR, Farah KP, de Melo FHC, Rezende SM. Complete reversal of bone marrow fibrosis after parathyroidectomy for secondary hyperparathyroidism. *Br J Haematol* 2017;178:500.
7. Bellavia M, Gioviale MC, Damiano G, Palumbo VD, Cacciabauda F, Altomare R, et al. Is secondary hyperparathyroidism-related myelofibrosis a negative prognostic factor for kidney transplant outcome? *Med Hypotheses* 2011;77:557-9.

Epiphyseal Cleft: A Misleading Radiologic Finding

A 2-year-old boy was referred to the emergency department because of temporary limping after falling from a wall (~80 cm). At admission, his physical examination was unremarkable; neither abnormal gait, pain, nor joint limitation in passive and active range of motion were observed. Due to the high-energy trauma, he underwent plain radiography, which showed a small, bipartite, and irregular epiphyseal nucleus of the right femoral head (**Figure 1, A**). Computed tomography and magnetic resonance imaging (MRI) were performed (**Figure 1, B and C**). Radiologic imaging demonstrated a double epiphyseal nucleus in which cortical bone and growth plate were preserved, and no lytic lesions were observed. Therefore, a diagnosis of epiphyseal cleft was made. After 6 months, the

toddler underwent a second radiograph, showing the same, unchanged, radiologic findings. No pain or other complaints were reported.

Epiphyseal clefts or defects are uncommon anatomical variants of the growth plates. They can potentially occur in each epiphysis but are most frequently seen on the basal epiphysis of the proximal phalanx of the big toe. Epiphyseal clefts are accidentally found on radiographs in an otherwise-healthy child as a clear, shining line dividing the epiphysis into 2 parts.¹ A tomography scan and/or an MRI are usually needed to exclude cartilaginous or cortical bone disruption, as well as bone malignancies. The main differential diagnosis (**Figure 2**) encompasses epiphyseal fracture, Legg–Calve–Perthes disease, and Langerhans cell histiocytosis. The rare

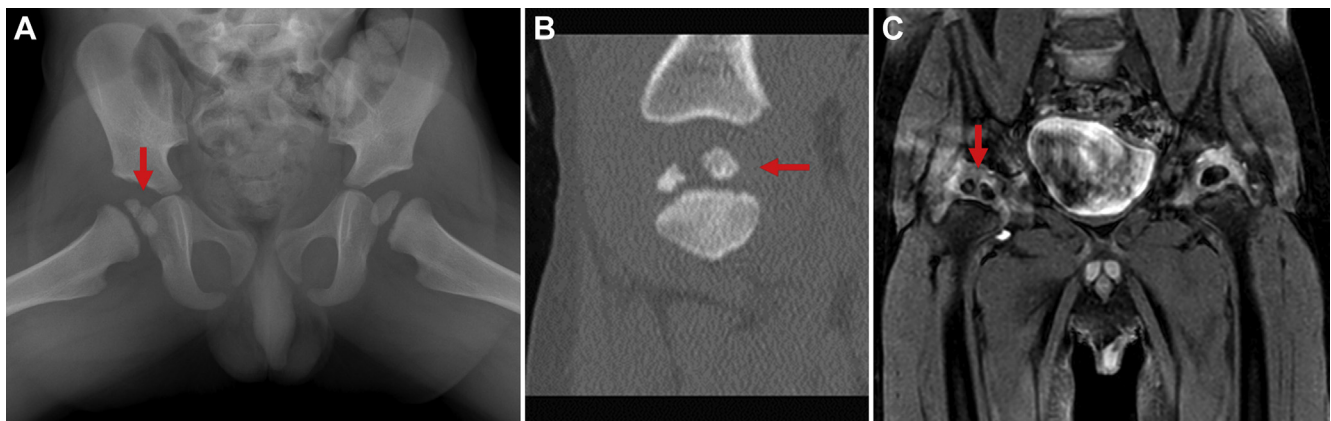

Figure 1. Epiphyseal cleft. **A**, On the hip radiograph, a radiolucent cleft (red arrow) divides into an irregular and flattened epiphyseal nucleus of the proximal femur. **B**, Computed tomography scan demonstrates a double epiphyseal nucleus (red arrow) without periosteal reaction, cortical disruption, or lytic lesion. **C**, Coronal MRI scan does not show any alteration of signal intensity (red arrow).

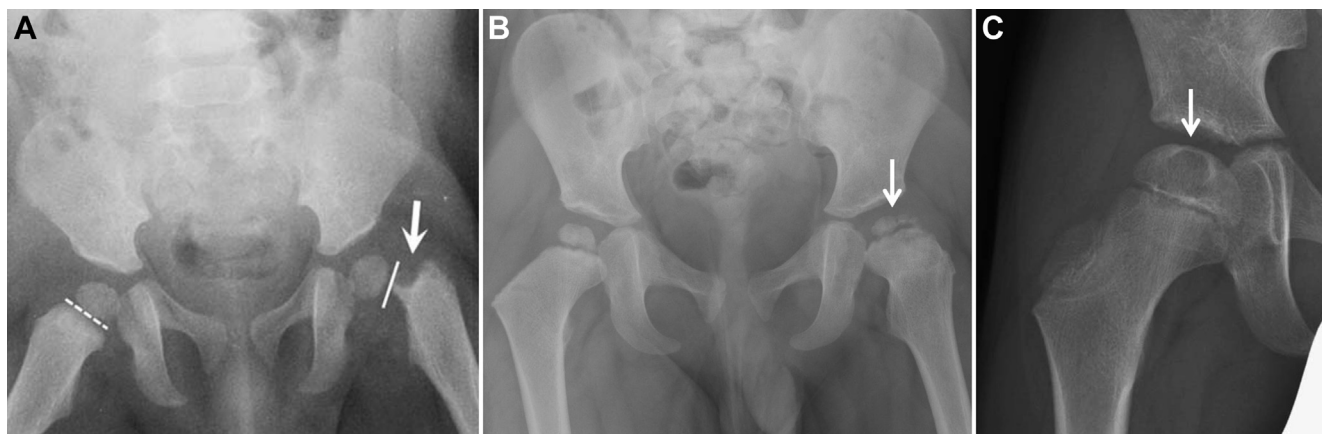

Figure 2. Hip radiographs are shown of the main differential diagnoses. **A**, Epiphyseal fracture: an anteroposterior radiograph of the pelvis demonstrates lateral displacement of the left proximal femur. In addition, the metaphysis is irregular with focal scalloping medially (arrow). Also present is medial rotation of the left femoral head (solid line); compare with the normal right femoral head (dashed line) (reprinted with permission from Shalaby-rana et al²). **B**, Legg-Calve-Perthes disease. **C**, Eosinophilic granuloma (Langerhans cell histiocytosis) (reprinted with permission from Goto et al⁷).

epiphyseal fractures of the proximal femur are usually related to major traumas or child abuse. Severe pain, hip limitation, and inability to bear weight are their typical clinical features, radiologically characterized by cortical disruption, periosteal reaction, or lateral displacement of the proximal femur.^{2,3} Legg-Calve-Perthes disease is an idiopathic aseptic necrosis of the femoral head, mainly seen in children from 4 to 8 years of age. Affected patients complain about a variable limp with activity-related pain, usually triggered by acute trauma.^{4,5} In early stages, MRI can show bone marrow edema and decreased enhancement in the femoral epiphysis, when radiographs are usually negative. Radiologic imaging can show fragmentation with mixed areas of radiolucency and calcifications of the physis.^{4,6} Finally, up to 80% of Langerhans cell histiocytosis lesions are eosinophilic granulomas, mainly localized in the skull or long bones; these are usually asymptomatic and accidentally found. They can cause local pain, swelling, and soft-tissue mass.⁷ Radiographs usually show round lytic lesions and periosteal reaction, with soft-tissue swelling on MRI. In summary, epiphyseal clefts are uncommon anatomical variants that may simulate some pathologic conditions in an otherwise-healthy child, and no further therapeutic measures are warranted.^{7,8} ■

We thank Dr Martina Bradaschia for the English revision of the manuscript.

Matteo Trevisan, MD

Pierandrea Elefante, MD

Department of Medicine, Surgery, and Health Sciences
University of Trieste
Trieste, Italy

Elisabetta Cattaruzzi, MD

Marco Rozzo, MD

Marco Carbone, MD

Egidio Barbi, Prof MD

Andrea Magnolato, MD

Institute for Maternal and Child Health
IRCCS Burlo Garofolo
Trieste, Italy

References

1. Harrison RB, Keats TE. Epiphyseal clefts. *Skeletal Radiol* 1980;7:23-7.
2. Shalaby-rana E, Hinds TS, Deye K, Jackson AM. Proximal femoral physeal fractures in children: a rare abusive injury. *Pediatr Radiol* 2020;50:1115-22.
3. Dial BL, Lark RK. Pediatric proximal femur fractures. *J Orthop* 2018;15:529-35.
4. Rosenfeld SB, Herring JA, Chao JC. Legg-Calve-Perthes disease: a review of cases with onset before six years of age. *J Bone Joint Surg Am* 2007;89:2712-22.
5. Divi SN, Bielski RJ. Legg-Calve-Perthes disease. *Pediatr Ann* 2016;45:e144-9.
6. Dillman JR, Hernandez RJ. MRI of Legg-Calve-Perthes disease. *Am J Roentgenol* 2009;193:1394-407.
7. Goto T, Nemoto T, Ogura K, Imanishi J, Hozumi T, Funata N. Eosinophilic granuloma of the capital femoral epiphysis. *J Pediatr Orthop Part B* 2011;20:157-61.
8. Zhang X, Zhou J, Chai X, Chen G, Guo B, Ni L, et al. The application of X-ray, computed tomography, and magnetic resonance imaging on 22 pediatric Langerhans cell histiocytosis patients with long bone involvement. *Medicine (Baltimore)* 2018;97:1-6.