CASE REPORT Corich et al., Access Microbiology 2024;6:000598.v4 DOI 10.1099/acmi.0.000598.v4



# Nephrogenic diabetes insipidus in a geriatric patient affected by SARS-CoV-2: complexity of a diagnosis, complexity of a virus

Maria Ada Corich<sup>1,\*</sup>, Michele Niero<sup>2</sup>, Lucia Corich<sup>3</sup>, Elisabetta Ferretti<sup>1</sup>, Paolo De Colle<sup>1</sup>, Stella Bernardi<sup>4,5</sup>, Giuliano Ceschia<sup>1</sup>, Gianfranco Sanson<sup>5</sup> and Michela Zanetti<sup>5</sup>

#### Abstract

**Background.** Coronavirus disease 2019 (COVID-19) has an important impact on the kidney through direct and indirect damage mechanisms. Most previous studies have highlighted lesions caused by this virus in the early segments of the nephron. However, due to the antigenic characteristics of the virus, with almost ubiquitous receptors, and the molecular release it triggers, the distal segments of the nephron could also be affected.

**Methods.** A 71 year-old-man with respiratory failure while suffering from severe acute respiratory syndrome coronavirus 2 (SARS-CoV-2) pneumonia presented with typical symptoms of diabetes insipidus after ~20 days of hospitalization. The water deprivation test led to the diagnosis of nephrogenic diabetes insipidus. The aetiological study was complex, in particular because of the patient's previous lithium therapy.

**Results.** The sequence of pathognomonic events typical of diabetes insipidus associated with anamnestic, clinical and laboratory evidence strongly supported the diagnosis of nephrogenic diabetes insipidus due to SARS-CoV-2 rather than other aetiologies.

**Conclusions.** The collecting duct could represent a target for SARS-CoV-2 infection, directly or indirectly, as a result of lesions of upstream portions of the nephron, which would cascade into the distal segment. Other molecules, besides angiotensin 2 converting enzyme, might be involved in facilitating the viral aggression. The complexity of the geriatric patient shows the importance of a comprehensive approach that integrates careful monitoring of clinical signs and symptoms and laboratory and instrumental tests. This is especially important in the context of SARS-CoV-2 infection and in the management of its unexpected complications.

# DATA SUMMARY

No data were required for the work to be reproduced.

# INTRODUCTION

Since the end of 2019, severe acute respiratory syndrome coronavirus 2 (SARS-CoV-2) has been responsible for a global health emergency, with millions of infections worldwide. Globally, since the beginning of the pandemic, there have been 772166517

Received 19 March 2023; Accepted 10 January 2024; Published 31 January 2024

Author affiliations: <sup>1</sup>Geriatric Unit, Azienda Sanitaria Universitaria Giuliano Isontina, Trieste, Italy; <sup>2</sup>Postgraduate School in Geriatrics, Department of Medical, Surgical and Health Sciences, University of Trieste, Trieste, Italy; <sup>3</sup>Microbiology and Virology Laboratory, Azienda Sanitaria Friuli Occidentale, Pordenone, Italy; <sup>4</sup>SS Endocrinologia, UCO Medicina Clinica, Cattinara University Hospital, Trieste, Italy; <sup>5</sup>Department of Medical, Surgical and Health Sciences, University of Trieste, Italy.

<sup>\*</sup>Correspondence: Maria Ada Corich, mariaada.corich@asugi.sanita.fvg.it

**Keywords:** severe acute respiratory syndrome coronavirus 2; nephrogenic diabetes insipidus; inflammation; angiotensin 2 converting enzyme; transmembrane serine protease type 2; polyuria; urinary osmolarity.

Abbreviations: ACE2, angiotensin 2 converting enzyme; ADH, antidiuretic hormone; AKI, acute kidney injury; AQP2, aquaporin-2; BIS-1, Berlin Initiative Study-1; COVID-19, coronavirus disease 2019; CTSL, cathepsin L; DAMPs, damage-associated molecular patterns; GFR, glomerular filtration rate; KDIGO, Kidney Disease Improving Global Outcomes; NDI, nephrogenic diabetes insipidus; RAAS, renin–angiotensin–aldosterone system; SARS-CoV-2, severe acute respiratory syndrome coronavirus 2; TMPRSS2, transmembrane serine protease type 2. 000598.v4 © 2024 The Authors

confirmed cases with 6981263 deaths (update: 22 November 2023) [1], of which 26577519 (192279 deaths) were in Italy (update: 22 November 2023) [2].

Although the respiratory system is the main target of the virus, several organs and apparatuses can be involved, resulting in multiorgan dysfunction [3–5], mainly due to the syndrome from cytokine release [6, 7]. Several cases of SARS-CoV-2-associated acute renal injury were reported [8, 9]. They were linked to direct and indirect mechanisms, including binding of the virus to the angiotensin 2 converting enzyme (ACE2) or other receptors, such as transmembrane serine protease type 2 (TMPRSS2), cathepsin L (CTLS) and cluster of differentiation 147 (CD147), as well as imbalance in the renin–angiotensin–aldosterone system (RAAS), cytokine activation and thrombotic events [9].

So far, evidence suggests that coronavirus disease 2019 (COVID-19)-related nephropathy predominantly involves the proximal nephron tract. Involvement of the distal segment resulting in nephrogenic diabetes insipidus (NDI) seems unusual, since it has been reported exclusively in intensive care units, with the concomitant use of sevoflurane [10]. However, this finding suggests the expansion of molecular analysis beyond the ACE2 – expressed mainly at the glomerular and tubule proximal level [9, 11] – considering other molecules present in several portions of renal tubulus potentially able to favour cell aggression by SARS-CoV-2 [12].

Diabetes insipidus is characterized by the excretion of large urinary volumes (polyuria, described as urinary volume >21 m<sup>-2</sup>  $24h^{-1}$  [13]) with low osmolarity and low specific gravity, together with an intense thirst.

It may be caused either by a deficiency of antidiuretic hormone (ADH) secretion by the hypothalamus and posterior pituitary gland (central diabetes insipidus) or by a renal resistance to the activity of ADH (nephrogenic diabetes insipidus).

Another cause of polyuria with low osmolarity and low specific gravity is excessive intake of liquids (primary polydipsia).

The diagnosis is confirmed by means of the water deprivation test.

We present the case of a 71-year-old man who developed NDI associated with SARS-CoV-2-related pneumonia during hospitalization for respiratory failure (May 2021). To our knowledge this complication has not been previously documented in the literature.

# METHODS

#### Premise

The patient's medical history included chronic kidney failure class KDIGO 3 on the nephroangiosclerotic basis, arterial hypertension, peripheral vasculopathy of the lower limbs with occlusion of the left common iliac artery, chronic psychosis and chronic obstructive pulmonary disease in an active smoker. Two recent hospitalizations due to urinary infection (October 2020) and community-acquired pneumonia (January 2019) were reported, with secondary transient worsening of renal function in both cases.

There was no evidence of previous hospitalizations due to dehydration, except as a result of infective episodes. No recent head trauma was documented.

From the interview with the caregivers, no previous symptoms ascribable to diabetes insipidus (e.g. polydipsia) were reported; conversely, low spontaneous water intake was described. The previously performed blood tests did not show frank hypernatraemia.

Medications included acetylsalicylic acid 100 mg, silodosine 8 mg and risperidone 1 mg; lithium therapy had been discontinued 2 years before, because of overdose with acute kidney failure.

#### In the emergency department

The patient was referred to the Emergency Department because of persistent fever and dysuria despite antibiotic treatment for a recent urinary tract infection. The RT-PCR analysis performed on nasopharyngeal swab showed positivity for SARS-CoV-2. The patient received intravenous hydration and was transferred to a nursing home for clinical monitoring and treatment. Blood and urine test results and volume of fluids at admission and during hospital stay are shown in Table 1.

#### In the nursing home

Twenty hours later, at nursing home admission, he presented with lethargy, deteriorated cognitive status and dysphagia, normal oxygen saturation in ambient air and clear lungs on auscultation. The following day steroids (methylprednisolone 40 mg i.v.), prophylactic enoxaparine and low-flow oxygen therapy were initiated because of altered breath sounds and initial desaturation. Chest X-ray showed an uneven parenchymal thickening at right lung bottom and many radiopaque small spots bilaterally at midbase fields. Antibiotic therapy with amoxicillin/clavulanic acid and clarithromycin was initiated.

Meanwhile, renal function deteriorated despite infusion of 5% dextrose solution up to  $100 \text{ ml h}^{-1}$  after nephrology consultation, while 24 h diuresis was ~1500 ml.

	In the emergency room	During hospitalization (19th day)	At transfer to non-COVID medicine (44th day)
Urea (mg dl-1)	81	35	60
Creatinine (mg dl <sup>-1</sup> )	2.5	1.55	2.07
Sodium (mEq l <sup>-1</sup> )	147	151	143
Potassium (mEq l <sup>-1</sup> )	4.12	4.03	5.2
Plasma osmolarity (mOsm kg <sup>-1</sup> )	-	305	292
Urine osmolarity (mOsm kg <sup>-1</sup> )	-	231	172
Urine specific gravity (g l <sup>-1</sup> )	-	1006	1008
Hydration (ml)	-	1920	2500
Diuresis (ml)	-	2300	2800

#### Table 1. Laboratory data

Given the need for closer monitoring of the hydro-electrolytic balance, the patient was transferred to the Geriatric Department after 8 days in the nursing home.

#### In the geriatric unit

At arrival, he was alert and able to execute simple orders. His blood pressure was 100/80 mmHg, heart rate 70 b.p.m., rhythmic and SpO<sub>2</sub> 96% with 41 of oxygen. A bladder catheter was placed, revealing clear urine. Skin and mucous membranes were dry. The vesicular murmur was broadly reduced. The patient presented with seborrheic skin on the face, amimic facies, reduced muscular trophism and plastic hypertone to the four limbs, with trochlea particularly noticeable on the wrists, tremor resting on the left hand; lower and upper limbs Mingazzini test was negative. The electrocardiogram showed sinus rhythm, with QRS axis of +30°.

The blood tests showed: creatinine 2.89 mg dl<sup>-1</sup>, sodium 156 mEq l<sup>-1</sup>, potassium 4.32 mEq l<sup>-1</sup>, albumin 2.88 g dl<sup>-1</sup>, PCR 35.9 mg dl<sup>-1</sup>, potassium 1474 ng mLFEU<sup>-1</sup>, haemoglobin 11 g dl<sup>-1</sup> and procalcitonin 0.29 ng ml<sup>-1</sup>.

Steroid therapy and enoxaparin were continued. The antibiotic was switched to piperacillin/tazobactam, adjusting the dose based on renal function, with a rapid clinical improvement of pneumonia. There were no clinical suspicions for either deep vein thrombosis or pulmonary embolism. Gas exchange was not suggestive of pulmonary embolism.

After stopping risperidone, the clinical picture of Parkinsonism improved, in particular the plastic hypertone and dysphagia, with recovery of swallowing ability. Further, the patient was progressively more reactive and showed greater ability to interact. The patient underwent physiotherapy, soon recovering autonomy in postural steps and walker-assisted gait.

The patient received hydration initially with 5% dextrose solution and then with Ringer's acetate and finally with isolyte, adjusting the infusion rate on the basis of the calculated water deficit [14], with progressive improvement of renal function, with daily diuresis of about 2000 ml, serum creatinine 1.5 mg dl<sup>-1</sup> and glomerular filtration rate (GFR) 44 ml min<sup>-1</sup> according to Berlin Initiative Study-1 (BIS1).

#### RESULTS

Surprisingly, the urinary volume, previously ~2000 ml/day, 18 days after admission increased to ~5000 ml/day, with a peak of 7300 ml in 24 h on the 25th day, in the absence of diuretic therapy. Urine presented low specific gravity and hyposmolarity, while increased serum osmolarity and persistent serum hypernatraemia were observed. In particular, on the 23rd day urine osmolarity and specific gravity were 231 mOsm kg<sup>-1</sup> and 1006 g l<sup>-1</sup>, respectively, while plasma osmolarity was 305 mOsm kg<sup>-1</sup> and natremia 149 mEq l<sup>-1</sup>. A provisional diagnosis of diabetes insipidus was formulated. On the 26th day a water deprivation test was performed, which confirmed the diagnosis (Fig. 1 and Table 2). The lack of a significant increase in urine osmolarity (excluding the diagnosis of polydipsia) and the modest increase of urine osmolarity 1 and 2 h after i.v. administration of desmopressin 2 µg led us to conclude that this was the nephrogenic form. Therefore, water supplementation therapy was started with benefit. This diagnosis has been also supported by the fact that a few months later the patient was hospitalized again for hypovolemic shock from serious dehydration with a natremia equal to 181 mEq l<sup>-1</sup>.

In light of the result of the water deprivation test, the endocrinology was consulted. It confirmed the diagnosis of nephrogenic diabetes insipidus and recommended free access to water, calculating a water requirement of approximately 2.5 l per day and the introduction of thiazide (hydrochlorthiazide 25 mg 1 tablet) if hypernatraemia persisted.

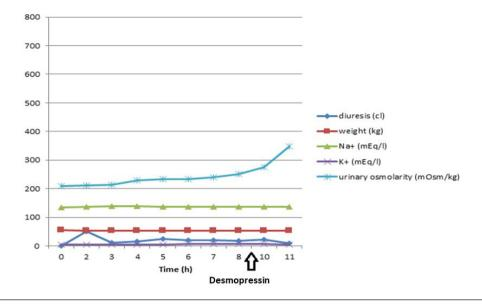

Fig. 1. Time course of significant clinical and laboratory parameters during water deprivation test.

Table 2. Water deprivation test for differential diagnosis among polydipsia, central diabetes insipidus and nephrogenic diabetes insipidus

Time (h)	Weight (kg)	Diuresis (ml)	Plasma osmolarity (mOsm kg <sup>-1</sup> )	Urinary osmolarity (mOsm kg <sup>-1</sup> )	Na + (mEq l <sup>-1</sup> )	K + (mEq l <sup>-1</sup> )		
0	54.5	0	284	210	135	5.06		
2	53.9	500	285	211	136	4.8		
3	53.65	120	287	214	139	5.2		
4	53.45	150	285	229	138	5.45		
5	53.4	250	286	234	136	5.41		
6	53.05	200	286	233	137	5.68		
7	52.8	200	289	241	136	5.87		
8	52.35	170	287	250	136	5.85		
9	Administration of 2µg of desmopressin							
10	-	210	287	275	136	5.69		
11	51.95	80	287	347	137	5.3		

#### DISCUSSION

The commonly reported complications associated with COVID-19 include myocarditis, pericarditis, restrictive lung disease, thromboembolic events, total or partial loss of taste and smell, anxiety, depression, post-traumatic disorder, chronic fatigue and myalgia [15], as well as central diabetes insipidus [16]. However, at present, many complications of COVID-19 are still unknown.

Here we describe for the first time the case of a patient who presented with NDI 2 weeks from the diagnosis of COVID-19-related pneumonia. Although SARS-CoV-2 infection could not be identified with certainty as the only cause of NDI, there are many reasons to suspect its active role in the aetiology of this condition.

Many studies have highlighted the involvement of the kidney in this disease, resulting in SARS-CoV-2-related nephropathy. Different degrees of clinical manifestations were described, from alterations in urinary sediment (haematuria, proteinuria, hyperkaliuria), to severe forms of AKI requiring dialysis treatment [8, 9, 14]. In most cases, low-grade proteinuria – probably due to a tubular damage – was documented, although high proteinuria or albuminuria were uncommon, suggesting a glomerular problem [9].

From a histopathological point of view, a post-mortem study on 26 patients who died from COVID-19 described the presence of acute tubular damage in optical microscopy. Another study employing electron microscopy found the presence of viral particles both inside the renal tubule cells and in the glomerular podocytes of a single patient [11]. In addition, another autopsy study on six patients revealed the presence of viral particles in all examined kidney portions [12].

With regard to molecular analysis, a large expression of ACE2, TMPRSS2 and CTSL, considered entry doors for SARS-CoV-2 in the cells, has been documented in different portions of renal tubules [17]. The presence of the transmembrane receptor CD147, which has recently been identified as a possible gateway for SARS-CoV-2 to enter the cell through a specific spike protein, has also been found ubiquitously in the kidney [9, 18].

More precisely, ACE2 seems to be more expressed in the glomerulus and proximal tubule [9, 17], although it is also present in the collecting duct [19]; TMPRSS2 seems to be very represented in the distal portions of the renal tubule [8] and CD147 is more expressed in the proximal renal tubule, although detected in all portions [9].

A recent consensus has classified the direct and indirect possible mechanisms of SARS-CoV-2-induced renal damage [20]. They highlight a multifactorial aetiology of this finding.

The direct mechanisms include both a cellular aggression due to the entry of the virus through the receptors described above and a reduction of ACE2 expression on cell membranes induced by the virus (through binding to the receptor itself) with consequent accumulation of angiotensin 2 and hyperactivation of RAAS; the latter phenomenon leads to a worsening of the inflammatory state, a tendency to fibrosis and vasoconstriction, a reduction in natriuresis and an increase in sodium reabsorption [9, 21] (Fig. 2).

A third direct mechanism is represented by overexpression and activation of many inflammatory cytokines, which can cause important dysfunctions in renal cells at the endothelial and tubular level; e.g.  $TNF-\alpha$ , through its receptors in the tubule, can induce cellular apoptosis.

Finally, a further direct mechanism is the induction of dysfunctions in renal microcirculation, due to the prothrombotic state linked to the disease, as demonstrated by the finding of fibrin deposits in the glomerular loops. The hypothesis of the involvement of renal microcirculation in COVID-19 is also supported by the finding of diffuse erythrocyte aggregation and obstruction in the lumen of glomerular and peritubular capillaries without platelets, red blood cell fragments, fibrin thrombi or fibrinoid necrosis.

Moreover, angiotensin II accumulation may promote an imbalanced RAAS activation, promoting vasoconstriction [22].

The indirect mechanisms of kidney damage are those related to the systemic effects of the virus or to the involvement of the kidney in virus-related damage to other organs. Some examples are fluid loss, due to hyperpyrexia or the gastrointestinal manifestations

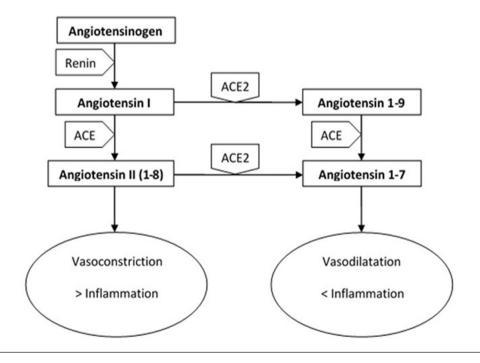

Fig. 2. Role of ACE2 in the RAAS.

of COVID-19, which can contribute to AKI; the use of nephrotoxic drugs for COVID-19 treatment, such as some antibiotics; or the release into circulation of DAMPs by other damaged organs, such as the lung [20, 23].

It is therefore clear that, due to characteristics previously described in our patient, there are several pathogenetic mechanisms that may have led to the development of NDI.

In addition, it should be noted that our patient had previously undergone chronic lithium therapy, although this was stopped ~2 years before due to the onset of AKI. Consequently, while discussing a possible SARS-CoV-2-linked aetiology of NDI, the role played by lithium should also be considered. Notably, chronic use of lithium is one of the most frequent causes of NDI onset. In this case, drug-related damage can be mediated by various molecular mechanisms, which act in particular in the internal medullary area of the collecting duct [24], mainly by blocking at various levels the vasopressin receptor signal transduction cascade or through the reduction of its expression, leading to a reduced expression of AQP2 in the main cells of the collecting duct [24].

As indicated by several studies, NDI is usually a concomitant event with lithium intake, with few cases showing onset of NDI even after several years of drug suspension, mainly in the post-surgical setting [25] or in patients with limited access to hydration [26].

This appears to be due to a slow recovery of AQP2 gene expression after lithium suspension, a loss of the renal medullary osmotic gradient, or a lithium-induced interstitial nephritis resulting in persistent renal failure [25]. The disease, which had remained silent until that moment, would be revealed by a limitation on free access to water.

Our patient, unlike those mentioned above [25, 26], had free access to water, both before and during hospitalization. Furthermore, he had been widely hydrated during the hyperpyrexia phase.

It is worth noting that neither the patient nor his family members had reported the presence of polydipsia or hypernatremia before hospital admission and hypernatremia was not documented by previous laboratory data. In addition, during previous hospitalizations, serum sodium had never been significantly elevated, even during dehydration induced by pyrexia and inflammation.

Finally, polyuria was not evident during hospitalization in the intermediate care facility and in the first phase of hospitalization in our unit, as demonstrated by normal diuresis and water intake monitoring. We can therefore conclude that the NDI developed by our patient may be due to SARS-CoV-2 viral infection, rather than to the previous use of lithium.

The peculiar complexity of geriatric medicine, which requires the unravelling of aspects that are often tangled up with the medical and pharmacological history and the actual clinical patient situation, was evident in this case. It is also clear how continuous clinical observation, parametric and laboratory monitoring, and involvement of family members are mandatory in order to guide us towards a correct diagnosis.

# CONCLUSIONS

The presented case, along with the review of the cited literature, underline the multifactorial aetiology of kidney damage induced by Sars-CoV-2.

This work analyses both the role of previous lithium therapy and the direct damage induced by Sars-CoV-2 on the lesion to the collecting tubule. It also discusses the reasons that support the diagnosis of nephrogenic diabetes insipidus caused by Sars-CoV-2 rather than lithium in our patient.

In particular, SARS-CoV-2 infection may have revealed the damage to the collecting duct, previously predisposed by the chronic use of lithium.

Physiologically, water absorption in the renal collecting duct is regulated by arginine vasopressin, through its V2 receptor and cyclic AMP signalling, resulting in increased expression of aquaporin-2 and its apical membrane targeting in the renal collecting duct cells. The arginine vasopressin–V2 receptor–aquaporin 2 pathway is disrupted in acquired NDI, resulting in the development of resistance of the renal collecting duct to arginine vasopressin [27].

Lithium inhibits vasopressin-stimulated cyclic adenosine monophosphate, reducing urinary concentrating ability [28].

The pathogenesis of central diabetes insipidus is the deficit of arginine vasopressin and not cellular resistance to it.

Instead, in favour of a purely viral damage, we emphasize that the chronology of the manifestations of NDI seems to correlate more with SARS-CoV-2 infection than with the use of lithium. Moreover previous infections did not result in a characteristic pattern of NDI, unlike what occurred after SARS-CoV-2.

Finally we speculate that the collecting duct could represent a receptor target in SARS-CoV-2-related infection, being particularly vulnerable to the pathogenetic mechanism triggered by COVID-19; other molecules, in addition to ACE2, whose role as a receptor for the virus is well known, may represent gateways and be implicated in the pathogenesis of kidney damage, even in

the distal portions of the nephron. This would be supported by their greater presence in these areas with consequent possible direct damage. Lastly, considering that renal damage from SARS-CoV-2 affects different parts of nephron, we could hypothesize that the involvement of the collecting duct, the last part of the functional unit, may also be a consequence of a damage cascade in the previous sectors.

Further molecular analyses at the receptor level of the collecting duct should be performed in relation to the possible sites of action of the virus and autopsy observations could help to understand whether Sars-CoV-2 damage to the proximal parts of the nephron can lead to alterations in the distal parts of the nephron.

#### Funding information

This work received no specific grant from any funding agency.

#### Acknowledgements

The authors are grateful to Mrs Maria Luisa Pittini for editing the English text.

#### Author contributions

M.A.C. treated the patient, designed the study and drafted manuscript. M.N. collaborated to collect data and draft the manuscript. L.C., P.D.C. and E.F. revised the manuscript. G.C. and S.B. provided study supervision. G.S. and M.Z. finalized the manuscript. All authors have read and approved the final manuscript.

#### Conflicts of interest

The authors declare that there are no conflicts of interest.

#### Consent to publish

Written informed consent for publication of his clinical details and images was obtained from the patient. A copy of the consent form is available for review by the Editor of this journal. We declare that this paper meets the criteria of the CARE checklist.

#### References

- WHO Coronavirus (COVID-19) dashboard; (n.d.). https://covid19. who.int/ [accessed 22 November 2023].
- Istituto Superiore di Sanità; (n.d.). https://www.epicentro.iss.it/ coronavirus/bollettino/Bollettino-sorveglianza-integrata-COVID-19\_5-gennaio-2022.pdf [accessed 22 November 2023].
- Ferrarese C, Silani V, Priori A, Galimberti S, Agostoni E, et al. An Italian multicenter retrospective-prospective observational study on neurological manifestations of COVID-19 (NEUROCOVID). Neurol Sci 2020;41:1355–1359.
- Azevedo RB, Botelho BG, Hollanda JVG de, Ferreira LVL, Junqueira de Andrade LZ, et al. Covid-19 and the cardiovascular system: a comprehensive review. J Hum Hypertens 2021;35:4–11.
- 5. Tian D, Ye Q. Hepatic complications of COVID-19 and its treatment. *J Med Virol* 2020;92:1818–1824.
- Huang C, Wang Y, Li X, Ren L, Zhao J, et al. Clinical features of patients infected with 2019 novel coronavirus in Wuhan, China. Lancet 2020;395:497–506.
- Moore JB, June CH. Cytokine release syndrome in severe COVID-19. Science 2020;368:473–474.
- Pan XW, Xu D, Zhang H, Zhou W, Wang LH, *et al.* Identification of a potential mechanism of acute kidney injury during the COVID-19 outbreak: a study based on single-cell transcriptome analysis. *Intensive Care Med* 2020;46:1114–1116.
- Gabarre P, Dumas G, Dupont T, Darmon M, Azoulay E, et al. Acute kidney injury in critically ill patients with COVID-19. Intensive Care Med 2020;46:1339–1348.
- Coppola S, Cenci S, Cozzolino M, Chiumello D. Sevoflurane sedation and nephrogenic diabetes insipidus in patients affected with severe acute respiratory syndrome coronavirus 2. Eur J Anaesthesiol 2021;38:438–441.
- Farkash EA, Wilson AM, Jentzen JM. Ultrastructural evidence for direct renal infection with SARS-CoV-2. J Am Soc Nephrol 2020;31:1683–1687.
- Su H, Yang M, Wan C, Yi L-X, Tang F, *et al.* Renal histopathological analysis of 26 postmortem findings of patients with COVID-19 in China. *Kidney Int* 2020;98:219–227.

- Di lorgi N, Napoli F, Allegri AEM, Olivieri I, Bertelli E, et al. Diabetes insipidus--diagnosis and management. *Horm Res Paediatr* 2012;77:69–84.
- 14. https://www.merckmanuals.com/medical-calculators/WaterDeficit-it.htm
- World Health Organization. What we know about long-term effects of COVID-19. The latest on the COVID-19 global situation & long-term sequelae; (n.d.). https://www.who.int/docs/defaultsource/coronaviruse/risk-comms-updates/update54\_clinical\_ long\_term\_effects.pdf?sfvrsn=3e63eee5\_8 [accessed 18 May 2021].
- Sheikh AB, Javed N, Sheikh AAE, Upadhyay S, Shekhar R. Diabetes insipidus and concomitant myocarditis: a late sequelae of COVID-19 infection. J Investig Med High Impact Case Rep 2021;9:2324709621999954.
- Ren X, Wang S, Chen X, Wei X, Li G, et al. Multiple expression assessments of ACE2 and TMPRSS2 SARS-CoV-2 entry molecules in the urinary tract and their associations with clinical manifestations of COVID-19. *Infect Drug Resist* 2020;13:3977–3990.
- Wang K, Chen W, Zhang Z, Deng Y, Lian J-Q, et al. CD147-spike protein is a novel route for SARS-CoV-2 infection to host cells. Signal Transduct Target Ther 2020;5:283.
- Song J, Zhu J, Chen W, Zhu G, Wang W, et al. Expression profiles revealed potential kidney injury caused by SARS-CoV-2: a systematic analysis of ACE2 and clinical lessons learned from this discovery. Aging 2021;13:10821–10832.
- Nadim MK, Forni LG, Mehta RL, Connor MJ Jr, Liu KD, et al. COVID-19-associated acute kidney injury: consensus report of the 25th Acute Disease Quality Initiative (ADQI) workgroup. Nat Rev Nephrol 2020;16:747–764.
- Bernardi S, Burns WC, Toffoli B, Pickering R, Sakoda M, et al. Angiotensin-converting enzyme 2 regulates renal atrial natriuretic peptide through angiotensin-(1-7). *Clin Sci* 2012;123:29–37.
- Vaduganathan M, Vardeny O, Michel T, McMurray JJV, Pfeffer MA, et al. Renin-angiotensin-aldosterone system inhibitors in patients with Covid-19. N Engl J Med 2020;382:1653–1659.
- Puelles VG, Lütgehetmann M, Lindenmeyer MT, Sperhake JP, Wong MN, et al. Multiorgan and renal tropism of SARS-CoV-2. N Engl J Med 2020;383:590–592.

- Rej S, Pira S, Marshe V, Do A, Elie D, *et al*. Molecular mechanisms in lithium-associated renal disease: a systematic review. *Int Urol Nephrol* 2016;48:1843–1853.
- 25. Shakaroun D, Nasser H, Munie S, Soman S. Nephrogenic diabetes insipidus after esophagectomy in a patient with remote history of lithium treatment: a case report. *Int J Surg Case Rep* 2019;57:71–73.
- 26. **Stone KA**. Lithium-induced nephrogenic diabetes insipidus. *J Am Board Fam Pract* 1999;12:43–47.
- 27. Dupuis C, Robert A, Gerard L, Morelle J, Laterre P-F, et al. Nephrogenic diabetes insipidus following an Off-label administration of sevoflurane for prolonged sedation in a COVID-19 patient and possible influence on aquaporin-2 renal expression. *Case Rep Anesthesiol* 2022;2022:3312306.
- Goo YJ, Song SH, Kwon OI, Kim M, Suh SH, et al. Venous thromboembolism and severe hypernatremia in a patient with lithiuminduced nephrogenic diabetes insipidus and acute kidney injury: a case report. Ann Palliat Med 2022;11:2756–2760.

The Microbiology Society is a membership charity and not-for-profit publisher.

Your submissions to our titles support the community – ensuring that we continue to provide events, grants and professional development for microbiologists at all career stages.

Find out more and submit your article at microbiologyresearch.org

# Peer review history

### VERSION 3

#### Editor recommendation and comments

https://doi.org/10.1099/acmi.0.000598.v3.1 © 2024 Allen D. This is an open access peer review report distributed under the terms of the Creative Commons Attribution License.

Danielle Allen; Queen's University Belfast, School of Biological Sciences, UNITED KINGDOM, Belfast

Date report received: 10 January 2024 Recommendation: Accept

**Comments**: I am pleased to tell you that your article has now been accepted for publication in Access Microbiology. The work presented is clear and the arguments well formed. The manuscript is well written and contributes to the literature. Thank you for addressing all reviewers comments satisfactorily and in a timely manner.

#### Author response to reviewers to Version 2

We reported Editor's comments and our changes here below.

The comments are highlighted in **bold**, the changes in *italics*.

"Thank you for submitting your revised manuscript for publication in Access Microbiology. After reviewing the manuscript, I'm happy that most of the reviewer's comments have been addressed. However, some minor changes are needed to include:

1. The numbered points should be discussed in complete sentences / paragraphs (lines 195-198, 202-217, 259-265, 270-284)

Done. We inserted the new complete sentences into the test (lines 194-197, 200-216, 258-267, 272-284).

2. The abstract can be improved. The background should not be describing what you have done in this study, this should be in the results or conclusion. The background should give a brief overview of the topic so far. The abstract should provide a concise summary of your research, highlighting the key contributions and innovations you have made.

Done. We modified the Background as you recommended (lines 28-32).

#### VERSION 2

#### Editor recommendation and comments

https://doi.org/10.1099/acmi.0.000598.v2.1

© 2023 Allen D. This is an open access peer review report distributed under the terms of the Creative Commons Attribution License.

Danielle Allen; Queen's University Belfast, School of Biological Sciences, UNITED KINGDOM, Belfast

Date report received: 21 December 2023 Recommendation: Minor Amendment

**Comments**: Thank you for submitting your revised manuscript for publication in Access Microbiology. After reviewing the manuscript, I'm happy that most of the reviewer's comments have been addressed. However, some minor changes are needed to include: 1. The numbered points should be discussed in complete sentences / paragraphs (lines 195-198, 202-217, 259-265, 270-284) 2. The abstract can be improved. The background should not be describing what you have done in this study, this should

be in the results or conclusion. The background should give a brief overview of the topic so far. The abstract should provide a concise summary of your research, highlighting the key contributions and innovations you have made.

#### Author response to reviewers to Version 1

#### POINT BY POINT RESPONSE

We reported comments and questions of the two reviewers here below.

Questions are highlighted in **bold**. Our answers are highlighted in *italics*.

#### Reviewer 1

Comments to Author: The case discusses nephrogenic diabetes insipidus as a result of COVID-19 pneumonia. Interesting findings have been presented and the phenomenon has not been widely reported. The case has been presented well but a few revisions have to be made for more coherence.

1. The case discusses nephrogenic diabetes insipidus as a result of COVID-19 pneumonia.

2. The case has been presented well. But a few details need to be specified:

#### -For how long was lithium discontinued?

*è Lithium therapy had been discontinued 2 years before.* 

We modified the sentence in order to clarify this point.

The new sentence (line 104) is: "Lithium therapy had been discontinued 2 years before, because of overdose with acute kidney failure".

#### -The d-dimer was elevated, was a ventilation perfusion scan performed at any point?

è A ventilation perfusion scan had not been performed since the high value of D-dimer was justified by: the patient's history (active smoker and age), the patient's physical examination, the positivity to the test for SARS CoV-2, the chest x-ray (pneumonia detection), the increase in inflammation indices, the improvement of the respiratory conditions with antibiotic and corticosteroid therapy. These reasons pointed towards pulmonary inflammation. Additionally, there were no specific signs and symptoms for deep vein thrombosis.

We inserted a short explanation into the text (lines 139-140).

#### -Did the patient need ECMO at any point?

è No, he didn't.

#### - What benefit was observed after performing the water deprivation test?

è The water deprivation test allowed us:

- to exclude the diagnosis of central diabetes insipidus, demonstrating reduced renal sensitivity to the action of vasopressin (typical of nephrogenic diabetes insipidus) rather than reduced production and secretion of vasopressin at the level of the hypothalamus and pituitary gland (typical of central diabetes insipidus). In fact, treatment with desmopressin resulted in only a modest increase in urinary osmolarity;

- to exclude the diagnosis of polydipsia as the water deprivation did not lead to lower urine production and did not increase significantly plasma and urinary osmolarity.

#### -How was the patient at follow-up?

è Nephrogenic diabetes insipidus of our patient remained a permanent pathology; in fact, a few months later he was hospitalized again for hypovolemic shock in serious dehydration with a natremia equal to 181 mEq/L.

We inserted a new sentence into the text (lines 162-164).

#### 3. Line 29 should be rephrased.

Done.

The new sentence (lines 28-30) is:

"We describe the alteration of the last part of the nephron induced by Sars-CoV-2. Most previous studies have highlighted lesions caused by this virus in the early segments of the nephron".

#### Remove numbers from diagnostic criteria in lines 75-77

#### Done.

In addition, we have rephrased the sentence (lines 80-84) to make it clearer.

The new sentence is: "It may be caused either by a deficiency of antidiuretic hormone (ADH) secretion by the hypothalamus and posterior pituitary gland (central diabetes insipidus) or by a renal resistance to the activity of ADH (nephrogenic diabetes insipidus). Another cause of polyuria with low osmolarity and low specific gravity is excessive intake of liquids (primary polydipsia)".

#### Line 79" for the first time" is redundant, please delete

Done (line 86).

Line 78 "differential diagnosis", the sentence previously just mentions 1 diagnosis. Better to rephrase as "the diagnosis" was confirmed by...

Done (line 85).

#### Line 160 change "most reported" to commonly reported

*Done (line 171).* 

"Every clinical and laboratory result was reviewed by a fellow endocrinologist who has definitely confirmed the diagnosis of nephrogenic diabetes insipidus", please rephrase this sentence to endocrinology was consulted.

Done (line 165).

#### Additionally, what did endocrinology recommend in terms of management.

We formulated a new sentence with recommendations of the endocrinology.

The new sentence (lines 165-168) is:

"In light of the result of the water deprivation test, the endocrinology was consulted. It confirmed the diagnosis of nephrogenic diabetes insipidus and recommended free access to water, calculating a water requirement of approximately 2 and a half liters per day and the introduction of thiazide (hydrochlorthiazide 25 mg 1 tablet) if it persists hypernatremia".

I would suggest discussing the numbered points in complete sentences, with the paragraph to start by "The etiology of this finding seems multifactorial". The same pattern should be followed in conclusion and the conclusion should suggest points for investigation in future.

Done.

We added your suggested sentence (line 200 and line 257) and described points for future investigations in conclusion (lines 285-288).

# 4. There is not enough discussion to suggest hypothesis 4. induction of dysfunctions in renal microcirculation, due to the prothrombotic state linked to the

COVID-19 disease, as demonstrated by the finding of fibrin deposits in the glomerular loops.

Done.

We inserted the following sentences into the text (lines 212-217):

"The hypothesis of the renal microcirculation involvement in COVID-19 is also supported by the finding of diffuse erythrocyte aggregation and obstruction in the lumen of glomerular and peritubular capillaries without platelets, red blood cell fragments, fibrin thrombi or fibrinoid necrosis.

*Moreover, angiotensin II accumulation may promote an imbalanced RAAS activation, promoting vasoconstriction.*" (new reference: 22)

# Reference 25 should be discussed a bit more to compare with the fact that the patient is still susceptible to the damage given 8 years benchmark has not passed yet.

Done.

We added a new sentence (lines 240-242): "Our patient, unlike the ones above mentioned (25, 26), could have free access to water, both before and during hospitalization. Furthermore, he had been widely hydrated during the hyperpyrexia phase."

*In addition, as already reported in the Discussion (lines 243-246), "It is worth noting that neither the patient nor his family members had reported the presence of polydipsia or hypernatremia before hospital admission and hypernatremia was not documented by* 

previous laboratory data. In addition, during previous hospitalizations, serum sodium had never been significantly elevated, even during dehydration induced by pyrexia and inflammation".

It is important to know if the patient had a VTE/PE/DVT at any point because of the features in Goo YJ, et al. Venous thromboembolism and severe hypernatremia in a patient with lithium-induced nephrogenic diabetes insipidus and acute kidney injury: a case report.Ann Palliat Med. 2022 Aug;11(8):2756-2760. doi: 10.21037/apm-21-2025.

è No clinical suspicion of VTE/PE/DVT was evident in our patient. The respiratory condition improved with antibiotic and corticosteroid therapy (see previous answer on D-dimer).

We inserted a new sentence into the text (lines 139-140).

Additionally, Goo et al. also discusses about how lithium impacts arginine system which should be mentioned to support the lithium hypothesis given how recent literature now groups NDI and CDI as arginine disorders.

We added new sentences (line 266-269) as follows:

"Lithium inhibits vasopressin-stimulated cyclic adenosine monophosphate, resulting in reduced diffusion of water through water channels in the cell membrane of the collecting tubule, reducing urinary concentrating ability (28). The pathogenesis of central diabetes insipidus is the deficit of arginine vasopressin and not cellular resistance to it".

#### Please include Dupuis et al. in your discussion that reports another case of NDI. https://pubmed.ncbi.nlm.nih.gov/35310519/.

Done.

We added a new sentence (line 261-265) as follows:

"Phisiologically, water absorption in renal collecting duct is regulated by arginine vasopressin, through its V2 receptor and cyclic AMP signaling, resulting in increased expression of aquaporin-2 and its apical membrane targeting in the renal collecting duct cells. The arginine vasopressin- V2 receptor- aquaporin 2 pathway is disrupted in acquired NDI, resulting in the development of resistance of collecting duct to arginin vasopressin (27)".

#### **Reviewer 2**

Comments to Author:

I have carefully reviewed your work and would like to provide you with some feedback and suggestions for improvement.

1. The abstract of your paper can be improved to better emphasize the novelty of your study. The abstract should provide a concise summary of your research, highlighting the key contributions and innovations you have made. Consider revising the abstract to clearly articulate the unique aspects and significance of your work, attracting readers' attention and motivating them to explore your paper further.

Done.

We modified the Abstract according to your suggestions (lines 29-32).

2. Some of the references cited in the manuscript are quite old. I recommend replacing them with more recent studies available in the literature. This will ensure that your work is aligned with the latest advancements in the relevant research field.

Done.

We added more recent references, such as 22, 27 and 28 and updated the epidemiological data (references 1 and 2).

3. I have identified some language, grammar, and punctuation errors that require attention and correction. I kindly request your cooperation in refining these aspects to ensure that the clarity and rigor of the manuscript aligns with the high standards of the journal.

Done.

We reviewed and improved the language, grammar and punctuation of the entire text.

# VERSION 1

#### Editor recommendation and comments

https://doi.org/10.1099/acmi.0.000598.v1.5

© 2023 Allen D. This is an open access peer review report distributed under the terms of the Creative Commons Attribution License.

Danielle Allen; Queen's University Belfast, School of Biological Sciences, UNITED KINGDOM, Belfast

Date report received: 13 November 2023 Recommendation: Major Revision

**Comments**: Thank you for submitting your manuscript for publication in Access Microbiology. It has been examined by expert reviewers who have concluded that the work is of potential interest to the readership of Access Microbiology. However, based on the comments received, it is clear that a major revision of this manuscript will be required before a decision can be made on its publication. I will be pleased to consider a revised manuscript along with a document including a point by point response to each of the reviewers comments. Your revised manuscript may be returned to one or more of the original reviewers, along with your itemised response to the reviewers' comments.

#### **Reviewer 2 recommendation and comments**

#### https://doi.org/10.1099/acmi.0.000598.v1.4

© 2023 Terzi M. This is an open access peer review report distributed under the terms of the Creative Commons Attribution License.

Merve Begum Terzi; Bilkent University Faculty of Engineering: Bilkent Universitesi Muhendislik Fakultesi, Electrical and Electronics Engineering, Ankara, TURKEY https://orcid.org/0000-0002-8680-3781

Date report received: 12 November 2023 Recommendation: Major Revision

**Comments**: Dear Authors, I have carefully reviewed your work and would like to provide you with some feedback and suggestions for improvement. 1. The abstract of your paper can be improved to better emphasize the novelty of your study. The abstract should provide a concise summary of your research, highlighting the key contributions and innovations you have made. Consider revising the abstract to clearly articulate the unique aspects and significance of your work, attracting readers' attention and motivating them to explore your paper further. 2. Some of the references cited in the manuscript are quite old. I recommend replacing them with more recent studies available in the literature. This will ensure that your work is aligned with the latest advancements in the relevant research field. 3. I have identified some language, grammar, and punctuation errors that require attention and correction. I kindly request your cooperation in refining these aspects to ensure that the clarity and rigor of the manuscript aligns with the high standards of the journal. Best regards.

*Please rate the quality of the presentation and structure of the manuscript* Good

*To what extent are the conclusions supported by the data?* Partially support

*Do you have any concerns of possible image manipulation, plagiarism or any other unethical practices?* No

*Is there a potential financial or other conflict of interest between yourself and the author(s)?* No

If this manuscript involves human and/or animal work, have the subjects been treated in an ethical manner and the authors complied with the appropriate guidelines?

Yes

#### **Reviewer 1 recommendation and comments**

https://doi.org/10.1099/acmi.0.000598.v1.3 © 2023 Javed N. This is an open access peer review report distributed under the terms of the Creative Commons Attribution License.

Nismat Javed; BronxCare Health System, New York, UNITED STATES https://orcid.org/0000-0002-8756-927X

Date report received: 18 May 2023 Recommendation: Minor Amendment

Comments: The case discusses nephrogenic diabetes insipidus as a result of COVID-19 pneumonia. Interesting findings have been presented and the phenomenon has not been widely reported. The case has been presented well but a few revisions have to be made for more coherence. 1. The case discusses nephrogenic diabetes insipidus as a result of COVID-19 pneumonia. 2. The case has been presented well. But a few details need to be specified: -For how long was lithium discontinued? -The d-dimer was elevated, was a ventilation perfusion scan performed at any point? -Did the patient need ECMO at any point? -What benefit was observed after performing the water deprivation test? -How was the patient at follow-up? 3. Line 29 should be rephrased. Remove numbers from diagnostic criteria in lines 75-77 Line 79" for the first time" is redundant, please delete Line 78 "differential diagnosis", the sentence previously just mentions 1 diagnosis. Better to rephrase as "the diagnosis" was confirmed by ... Line 160 change "most reported" to commonly reported "Every clinical and laboratory result was reviewed by a fellow endocrinologist who has definitely confirmed the diagnosis of nephrogenic diabetes insipidus", please rephrase this sentence to endocrinology was consulted. Additionally, what did endocrinology recommend in terms of management. I would suggest discussing the numbered points in complete sentences, with the paragraph to start by "The etiology of this finding seems multifactorial". The same pattern should be followed in conclusion and the conclusion should suggest points for investigation in future. 4. There is not enough discussion to suggest hypothesis 4. induction of dysfunctions in renal microcirculation, due to the prothrombotic state linked to the COVID-19 disease, as demonstrated by the finding of fibrin deposits in the glomerular loops. Reference 25 should be discussed a bit more to compare with the fact that the patient is still susceptible to the damage given 8 years benchmark has not passed yet. It is important to know if the patient had a VTE/PE/DVT at any point because of the features in Goo YJ, et al. Venous thromboembolism and severe hypernatremia in a patient with lithium-induced nephrogenic diabetes insipidus and acute kidney injury: a case report. Ann Palliat Med. 2022 Aug;11(8):2756-2760. doi: 10.21037/apm-21-2025. Additionally, Goo et al. also discusses about how lithium impacts arginine system which should be mentioned to support the lithium hypothesis given how recent literature now groups NDI and CDI as arginine disorders. Please include Dupuis et al. in your discussion that reports another case of NDI. https://pubmed.ncbi.nlm.nih.gov/35310519/.

*Please rate the quality of the presentation and structure of the manuscript* Good

*To what extent are the conclusions supported by the data?* Partially support

*Do you have any concerns of possible image manipulation, plagiarism or any other unethical practices?* No

*Is there a potential financial or other conflict of interest between yourself and the author(s)?* No

If this manuscript involves human and/or animal work, have the subjects been treated in an ethical manner and the authors complied with the appropriate guidelines?

Yes

#### SciScore report

https://doi.org/10.1099/acmi.0.000598.v1.1 © 2023 The Authors. This is an open-access article report distributed under the terms of the Creative Commons License.

#### iThenticate report

https://doi.org/10.1099/acmi.0.000598.v1.2 © 2023 The Authors. This is an open-access article report distributed under the terms of the Creative Commons License.