Synchronous Melanomas Within Nevus Spilus

Federico Sansoni¹, Ludovica Toffoli¹, Alberto Zacchi³, Marina Agozzino¹, Iris Zalaudek¹, Nicola Di Meo¹, Maria Antonietta Pizzichetta^{1,2}

- 1 Dermatology Clinic of Trieste, Maggiore Hospital, University of Trieste, Trieste, Italy
- 2 Division of Medical Oncology Preventive Oncology, National Cancer Institute, Aviano, Italy
- 3 Patology Department of Trieste, Cattinara Hospital, University of Trieste, Italy

Citation: Sansoni F, Toffoli L, Zacchi A, et al. Synchronous Melanomas Within Nevus Spilus. *Dermatol Pract Concept.* 2024;14(1):e2024025. DOI: https://doi.org/10.5826/dpc.1401a25

Accepted: May 22, 2023; Published: January 2024

Copyright: ©2024 Sansoni et al. This is an open-access article distributed under the terms of the Creative Commons Attribution-NonCommercial License (BY-NC-4.0), https://creativecommons.org/licenses/by-nc/4.0/, which permits unrestricted noncommercial use, distribution, and reproduction in any medium, provided the original authors and source are credited.

Funding: None.

Competing Interests: None.

Authorship: All authors have contributed significantly to this publication.

Corresponding Author: Federico Sansoni MD, Dermatology Clinic of Trieste, Maggiore Hospital, University of Trieste, Trieste, Italy. Phone: +39 0403992056 Email: federicosansoni95@gmail.com

Dear Editor,

Nevus spilus (NS), also known as speckled lentiginous nevus, is a hyperpigmented macule or patch with superimposed darker speckles that usually appears in infancy or childhood.

It corresponds to a focal proliferation of melanocytes along the basal layer of the epidermis within a lentiginous background. The speckles display the histological features of different type of nevi such as junctional, intradermal, dysplastic, Spitz and blue nevus. NS can be divided into 3 categories regarding its dimension: small if >1.5 cm, medium from 1.5 to 19.9 cm and large if >20 cm [1,2].

The possible occurrence of melanoma within the nevus has been described in literature in about 40 cases to date, usually in patients aged around 50 years [3,4]. The presence of NS since birth, the dimension over 4 cm in diameter, the giant or zosteriform type are associated with higher risk to develop melanoma [4]. The frequency of this transformation is significant, but it appears to be lower than congenital nevi of the same size[4].

Herein we report the case of a 72-year-old male with 2 melanomas within a NS. He came to our department for his first

skin examination, there was no personal or family history of skin cancers. On the right upper quadrant of the abdomen, we noticed a 5.5x1.8 cm speckled lentiginous nevus with a small hyperpigmented slightly palpable lesion measured 6x5mm. Dermoscopy showed within the lentiginous background a reddish area and an irregular pigmented network with some peripheral streaks (suggestive of melanoma) and comedo-like openings in the center (suggestive of seborrheic keratosis).

Histological analysis of the biopsied sample revealed a superficially spreading melanoma with a Breslow thickness of 0.3mm (pT1a) with lichenoid regression and acanthosis. A further surgical excision was carried out with the complete removal of the NS. In the new skin sample an in-situ melanoma outbreak was also found. Dermatological follow-up is now performed every 6 months.

NS can be seen as a "melanocytic garden" in which different lesions can grow based on the melanocyte differentiation pathway. Up to date, NS is usually not considered as a precursor of melanoma nevertheless, his malignant potential is described in literature. In the reported few cases of melanoma the most common types of melanoma were superficially spreading melanoma (68%) and nodular melanoma

Table 1. The features of the cases of synchronous melanomas within a nevus spilus in literature.

Sex	Age	NS present since	Dimensions of NS	Location	Breslow (mm)	Note
M^6	28	unknow	5 cm	left arm	0.7 mm; 0.7 mm; 0.3 mm	no ulceration
M^4	32	infancy	10 cm	Intergluteal groove	3.5 mm; 1.25 mm	CDKN2A+
\mathbf{M}^5	60	childhood	15x10 cm	Medial left calf	0.8 mm; 0.8 mm	no ulceration
\mathbf{M}^3	83	birth	27 cmx10 cm	right arm and forearm	2.51 mm; 1.18 mm; in situ	no ulceration

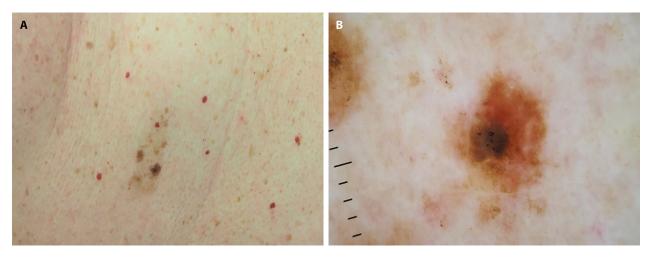

Figure 1. (A) Nevus spilus of the right upper quadrant of the abdomen. Dermoscopy revealed macules and papules within a patch of tanto-brown hyperpigmentation. In particularly, an hyperpigmented papule on the left inferior part of the nevus was noticed. (B) Dermoscopy revealed irregular pigmented network with a reddish area and some peripheral streaks. Moreover, SK features such as comedo-like openings and milia-like cysts were observed.

(16%), in rare cases also melanoma in situ. Our case confirms the presence of the most frequent histotype, but also highlights the occurrence of synchronous melanoma in situ. Only 4 cases of synchronous melanomas within a NS are reported [3-6] (Table 1).

Dermoscopically, in our case the presence of melanoma was also partially hidden by seborrheic keratosis features, however considering the possibility of melanoma within a NS a biopsy was necessary to solve the diagnostic problem.

Changing pigmented areas or nodules require selective biopsy for histological examination. In the case of a positive histological test, a complete excision of the entire NS is required, in order to search for any multifocal melanomas such as in our case.

References

 Corradin MT, Cacitti V, Giulioni E, Patriarca MM, Vettorello A. Nevus Spilus: A Review of the Literature. SM Dermatology Journal. 2015;1(1):1-7.

- Corradin MT, Zattra E, Fiorentino R, Alaibac M, Belloni-Fortina A. Nevus spilus and melanoma: Case report and review of the literature. *J Cutan Med Surg.* 2010;14(2):85-89. DOI:10.2310/7750.2009.08090. PMID: 20338124.
- Brito MH, Dionísio CS, Fernandes CM, Ferreira JC, Rosa MJ, Garcia MM. Synchronous melanomas arising within nevus spilus. An Bras Dermatol. 2017;92(1):107-109. DOI: 10.1590 /abd1806-4841.20175230. PMID: 28225967. PMCID: PMC5312189.
- Abecassis S, Spatz A, Cazeneuve C, et al. Mélanome sur naevus spilus: 5 observations [Melanoma within naevus spilus: 5 cases]. Ann Dermatol Venereol. 2006;133(4):323-328. DOI: 10.1016 /s0151-9638(06)70909-7. PMID: 16733445.
- Meguerditchian AN, Cheney RT, Kane JM. Nevus spilus with synchronous melanomas: case report and literature review. *J Cutan Med Surg*. 2009;13(2):96-101. DOI:10.2310/7750 .2008.07090. PMID: 19298778.
- Piana S, Gelli MC, Grenzi L, Ricci C, Gardini S, Piana S. Multifocal melanoma arising on nevus spilus. *Int J Dermatol*. 2006;45(11):1380-1381. DOI: 10.1111/j.1365-4632.2006. 03110.x. PMID: 17076737.